

Printed Version of

Indian Internet Journal of Forensic Medicine & Toxicology

A Peer Reviewed Quarterly Journal

(Abstracted in Indian Science Abstracts, Indian Citation Index,
Google Scholar and Covered by Index Copernicus)



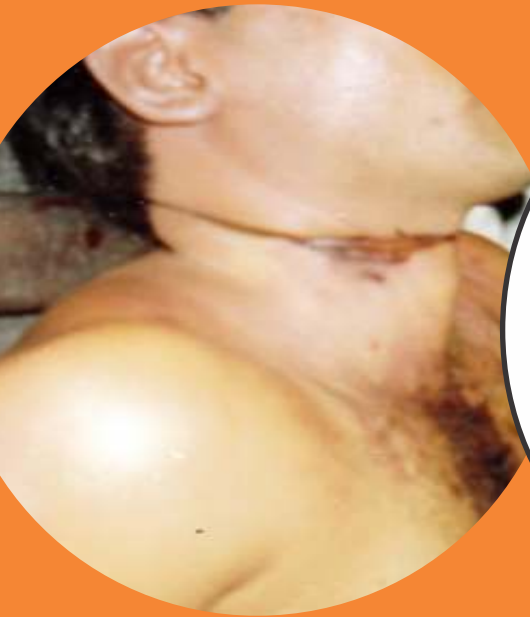

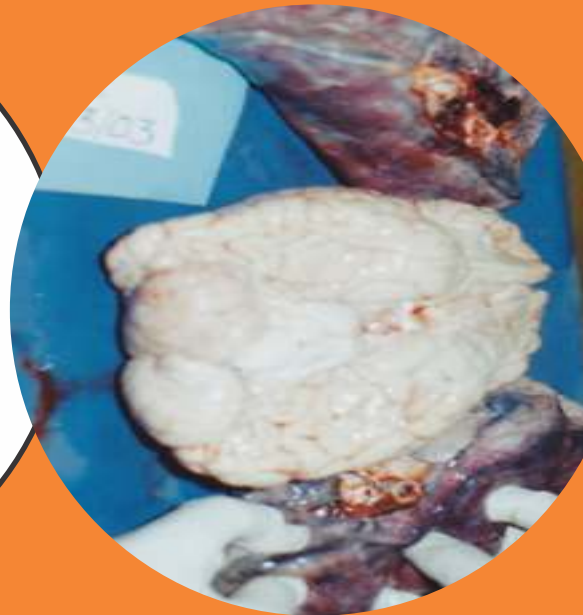

Founder Editor : **Prof. T.D. Dogra**

Editor : **Dr. Mukesh Yadav**



Print ISSN: 0973-1970
Online ISSN: 0974-4487

IndianJournals.com
A product of Diva Enterprises Pvt. Ltd.

Indian Internet Journal of Forensic Medicine and Toxicology

Vol. 19, No. 1, January-March 2021

Editorial Board	Contents	Page No.
Founder Prof. Dogra TD	<i>Original Articles</i>	
Editor Dr. Mukesh Yadav	<i>Importance of Psychological Autopsy in Forensic Science</i> <i>Pallavi Mohanty, Mahipal Singh Sankhla and Rajeev Kumar</i>	1-6
Assistant Editors Dr. Lalwani S Dr. Srivastav PC	<i>Estimation of Stature by Foot Length in Adult Males in a Tertiary Centre in Bihar</i> <i>R.B. Gupta, Jyotish Guria, Mohammad Intekhab Alam Chand and Fakhar Alam</i>	7-10
Members Prof. Javed Usmani Prof. PC Dikshit Prof. SK Verma Prof. Dalbir Singh Prof. Atul Murari Prof. RK Gorea Prof. Ashok Srivastav Prof. Nagesh G Rao Prof. NK Agarwal Prof. OP Murty Prof. Gautum Biswas	<i>Variation in DNA Barcode of Rose Varieties</i> <i>Rajinder Kaur, Navpreet Kaur, Geetanjali Vij, Lakshay Kalra, Lalhrualtuangi, Kavita Dhiman, Poonam, Priyanka Sareen, Sanjeev Agrawal and Jagdish Rai</i>	11-15
	<i>Case Reports</i>	
	<i>Myocardial Bridging - An Incidental Finding at Autopsy</i> <i>Kalpana B. Rathod, Harish S. Tatiy, Leena A. Nakate and Raina K. Pohekar</i>	16-18
	<i>Not following COVID-19 Treatment and Protocol Leading to Death: Not a Case of Medical Negligence: Chhattisgarh High Court</i> <i>Mukesh Yadav and Mukesh Kumar Bansal</i>	19-22

ICFMT, its editor and publisher disclaim responsibility and liability for any statement of fact and opinion, originality of contents and of any copyright violations by the author.

Printed & Published by: Diva Enterprises Pvt. Ltd. on behalf of Indian Congress of Forensic Medicine and Toxicology **Printed at** Spectrum, 208 A/14A, Savitri Nagar, New Delhi 110 017, **Published at** Diva Enterprises Pvt. Ltd., B-9, A-Block, L.S.C., Naraina Vihar, New Delhi 110028, India, **Editor** Dr. Mukesh Yadav

Case Report

Myocardial Bridging - An Incidental Finding at Autopsy

Kalpana B. Rathod¹, Harish S. Tatiya², Leena A. Nakate³ and Raina K. Pohekar⁴

¹Associate Professor, ³Professor & HOD, ⁴Assistant Professor, Pathology Department, B.J. GMC, Pune, Maharashtra, India

²Assistant Professor, Forensic Medicine Department, B.J. GMC, Pune, Maharashtra, India

*Corresponding author email id: rkalpanaa11@rediffmail.com

Received: 22-01-2021; Accepted: 12-04-2021

ABSTRACT

A congenital coronary pathology described as a segment of coronary artery which courses through the myocardial wall beneath the muscle bridge is myocardial bridging. Although the myocardial bridging prognosis is benign, in medical literature have been also reported as sudden death. A 29-year-old male was died suddenly with the history of difficulty in breathing before death. The left anterior descending coronary artery was detected embedded deeply in the myocardium 1.8 cm from its coronary ostial origin. Also found anterior wall healed myocardial infarction. We analyzed sudden death case occurred because of myocardial bridging and the pathophysiological mechanisms in the light of medico-legal literature.

Keywords: Acute coronary syndrome, Myocardial bridging, Myocardial infarction, Autopsy

INTRODUCTION

Coronary arteries are normally distributed over the epicardial surface of the heart; however, they occasionally run a segmental intramyocardial course-Myocardial bridging. The myocardial bridge is an anomaly characterized by a typical intramyocardial route of a segment of one of the major coronary arteries. This anomaly is more frequent than previously thought, and its reported incidence varies from 1.5% to 16% ^[1]. Myocardial bridging usually has a benign prognosis, but some cases associated with myocardial ischemia, infarction, and sudden death have been reported ^[2-6].

The present case report is a good example of the clinical effects of a myocardial bridge. It is therefore interesting not only because of the rarity of the case, but also because

it brings the attention of cardiologists to an anomaly that is often neglected. Considering the epidemiological prevalence of this anomaly, clinical suspicion of a myocardial bridge would be warranted in all cases of typical or atypical chest pain in subjects who have a low probability of atherosclerosis because they are free from the traditional cardiovascular risk factors, particularly in the young.

CASE PRESENTATION

A 29 years old male, died suddenly with a history of difficulty in breathing & chest pain before death. We received autopsy organs of the above patient of whole heart, lungs pieces, liver pieces, spleen pieces, kidney pieces, Brain pieces. On gross examination of heart, left anterior descending artery (LAD) was situated in

pericardial fat after its origin for 0.8 cm, it was tunneled in the myocardium and covered by 0.5 cm thick muscle layer for 1 cm of its course- Myocardial bridging (Figure 1). Rest of the artery distally was again situated in fat and showed patent lumen. Serial cut sections through myocardium showed white fibrotic area on the anterior wall, adjacent to myocardial bridging.

On microscopic examination, sections studied through LAD from its origin, up to 0.8 cm showed an artery

situated in pericardial fat with patent lumen. LAD, 1.3 cm (Figure 2) from origin up to 1.8 cm showed artery situated in and covered by overlying muscle with patent lumen - Myocardial bridging (Figure 3). The rest of the course of LAD showed arteries in pericardial fat with patent lumen. Myocardium showed an area of fibrosis adjacent to myocardial bridging of LAD on anterior wall and a small area of interstitial fibrosis - Anterior wall healed myocardial infarction (Figure 4).



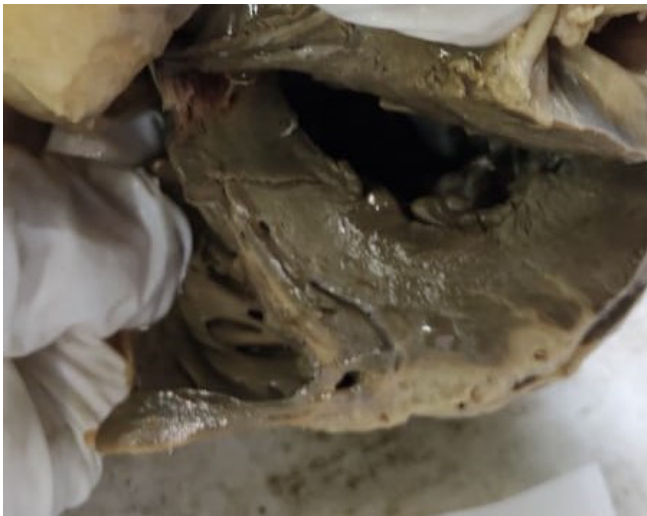

Figure 1: Gross photograph shows LAD 0.5 cm in the myocardium, 1cm away from its course

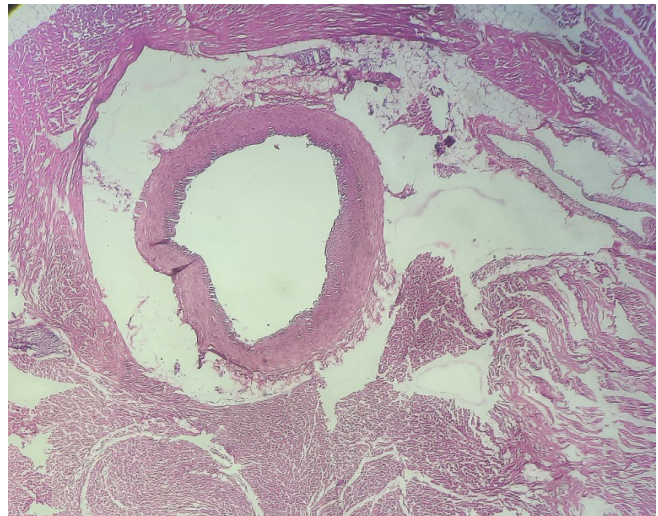

Figure 3: Microphotograph (H&E Stain) shows LAD 1.8 Cm from origin covered by muscle

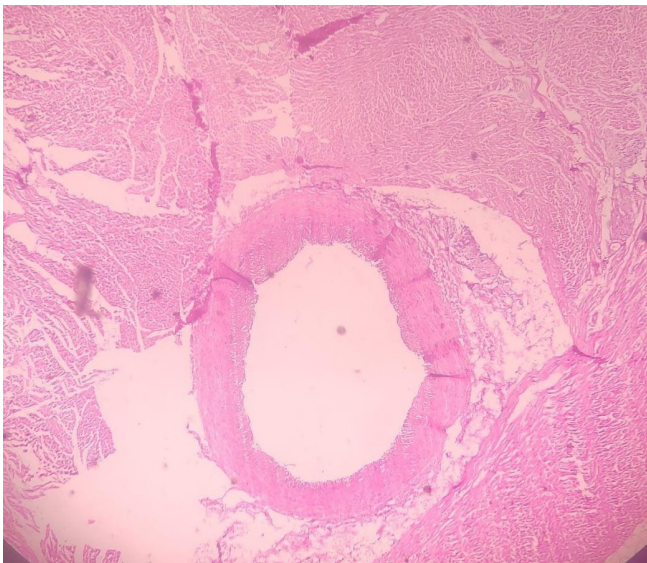

Figure 2: Microphotograph (H&E Stain) shows LAD 1.3 cm from origin covered by muscle

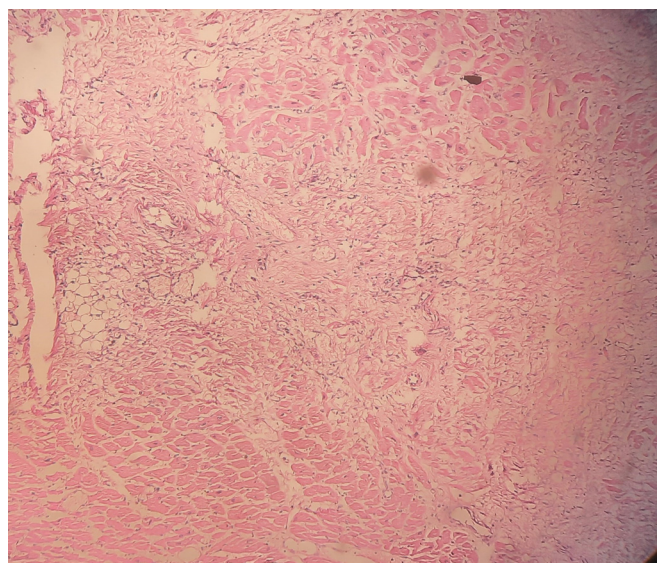

Figure 4: Microphotograph (H&E Stain) shows interstitial fibrosis - Healed myocardial infarction

DISCUSSION

On coronary arteriography myocardial bridging can be seen as an incidental finding. Its prevalence at 0.5 to 33% of all cases reported in previous studies [7]. Myocardial bridging rarely causes myocardial ischemia [8]. Also, it is often considered as a simple variant of the normal anatomy of coronary arteries. But previous reports have demonstrated its pathologic potential. The most frequent location of myocardial bridging is middle segment of the left anterior descending coronary artery. However, bridging on the circumflex branch of the left coronary artery, and right coronary arteries have been also reported [9-11]. In our case the left anterior descending coronary artery penetrated into myocardial muscle 1 cm proximal to its origin, and coursed intramural for 1.8 cm.

Kracoff *et al.* claimed the presence of a potential correlation between myocardial bridging, and arrhythmia in a 35-year-old male patient with newly onset angina, and recurrent attacks of syncope, which were firstly documented by electrophysiological methods [12].

As is known already, clinical diagnosis of myocardial bridging is impossible. Therefore, young individuals consulted to the hospital with chest pain, and similar cardiac complaints should be examined in detail. Besides, as is seen in our young patient with newly onset angina who was lost with a sudden death, it should not be forgotten that in suspect cases without any apparent cause of death, should be examined more carefully as for the presence of myocardial bridging.

To conclude, the prognosis of patients with myocardial bridges is not as benign as it was believed to be in the past. Clinical consequences of myocardial bridging range from angina to acute coronary syndrome to sudden cardiac death.

REFERENCES

- [1] Rossi L, Dander B, Nidasio GP, *et al.* Myocardial bridges and ischemic heart disease. *European Heart Journal.* 1980;1:239-1245.
- [2] Bestetti RB, Costa RS, Zucolotto S, *et al.* Fatal outcome associated with autopsy-proven myocardial bridging of the left anterior descending coronary artery. *European Heart Journal.* 1989;10:573-576.
- [3] Juillièrè Y, Berder V, Sutti-Selton CH, *et al.* Isolated myocardial bridges with angiographic milking of the left anterior descending coronary artery: A long-term follow-up study. *American Heart Journal.* 1995;129:663-665.
- [4] Tio RA, Van Gelder IC, Boonstra PW, *et al.* Myocardial bridging in a survivor of sudden cardiac near-death: Role of intracoronary doppler flow measurements and angiography during dobutamine stress in the clinical evaluation. *Heart.* 1997;77:280-282.
- [5] Agirbasli M, Martin GS, Stout JB, *et al.* Myocardial bridge as a cause of thrombus formation and myocardial infarction in a young athlete. *Clinical Cardiology.* 1997;20:1032-1036.
- [6] Cutler D, Wallace JM. Myocardial bridging in a young patient with sudden death. *Clinical Cardiology.* 1997;20:581-583.
- [7] Irvin RG. The angiographic prevalence of myocardial bridging in man. *Chest.* 1982;81:198-202.
- [8] Ferreira AG Jr, Trotter SE, Konig B Jr, *et al.* Myocardial bridges: morphological and functional aspects. *Britain Heart Journal.* 1991;66:364-367.
- [9] Polacek P, Kralovec H. Relation of myocardial bridges and loops on the coronary arteries to coronary occlusions. *American Heart Journal.* 1961;61:44-52.
- [10] Mohlenkamp S, Hort W, Ge J, *et al.* Update on myocardial bridging. *Circulation.* 2002;106:2616-2622.
- [11] Arjomand H, Al Salman J, Azain J, *et al.* Myocardial bridging of left circumflex coronary artery associated with acute myocardial infarction. *Journal of Invasive Cardiology.* 2000;12:431-434.
- [12] Kracoff OH, Ovsyshcher I, Gueron M. Malignant course of a benign anomaly: Myocardial bridging. *Chest.* 1987;92:1113-1115.

How to cite this article: Rathod KB, Tatiya HS, Nakate LA and Pohekar RK. Myocardial Bridging - An Incidental Finding at Autopsy. *Indian Internet Journal of Forensic Medicine & Toxicology* 2021; 19(1): 16-18.